ALR blocs périphériques

Membre inférieur



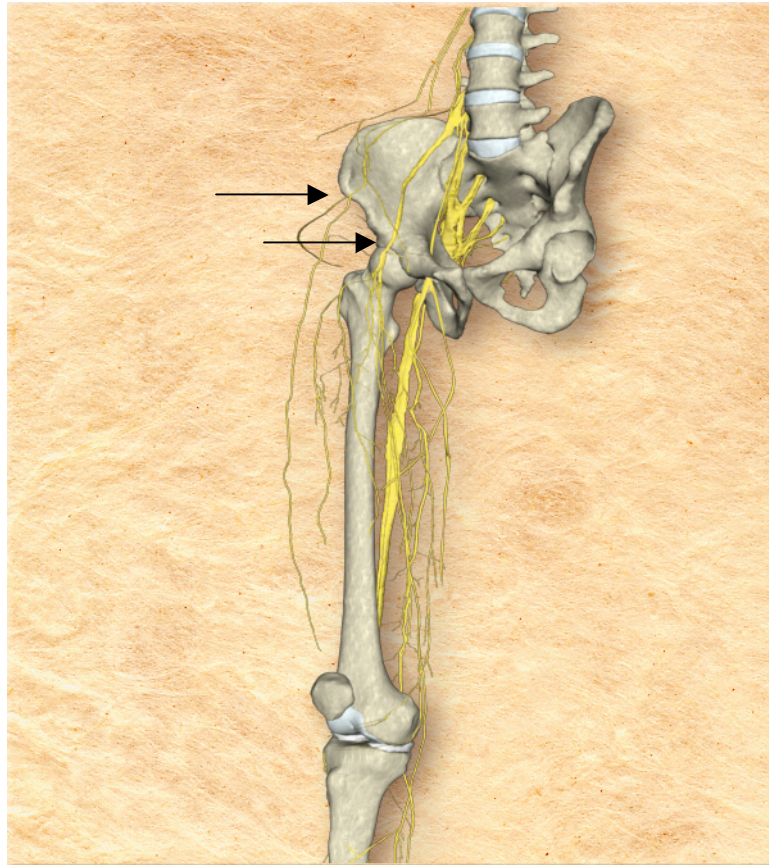

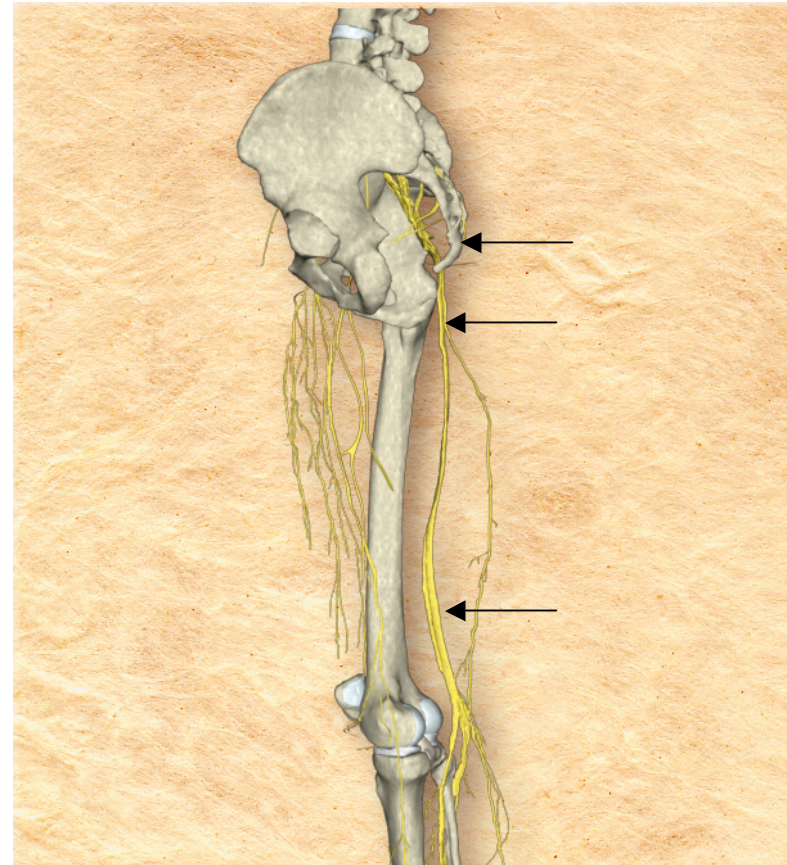

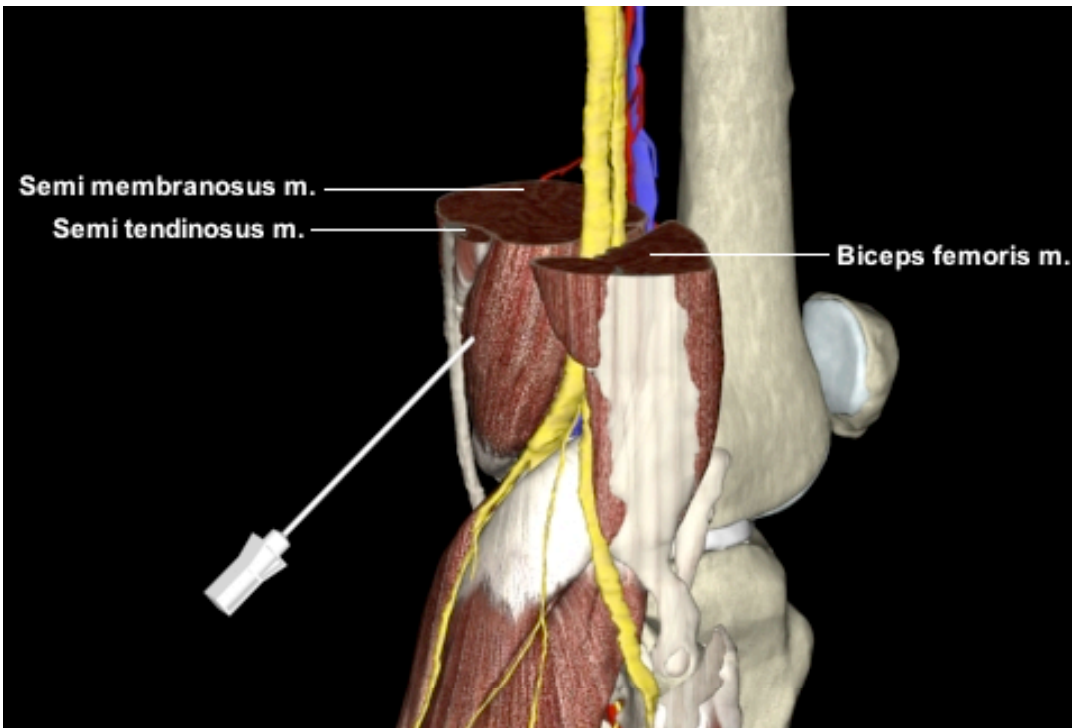

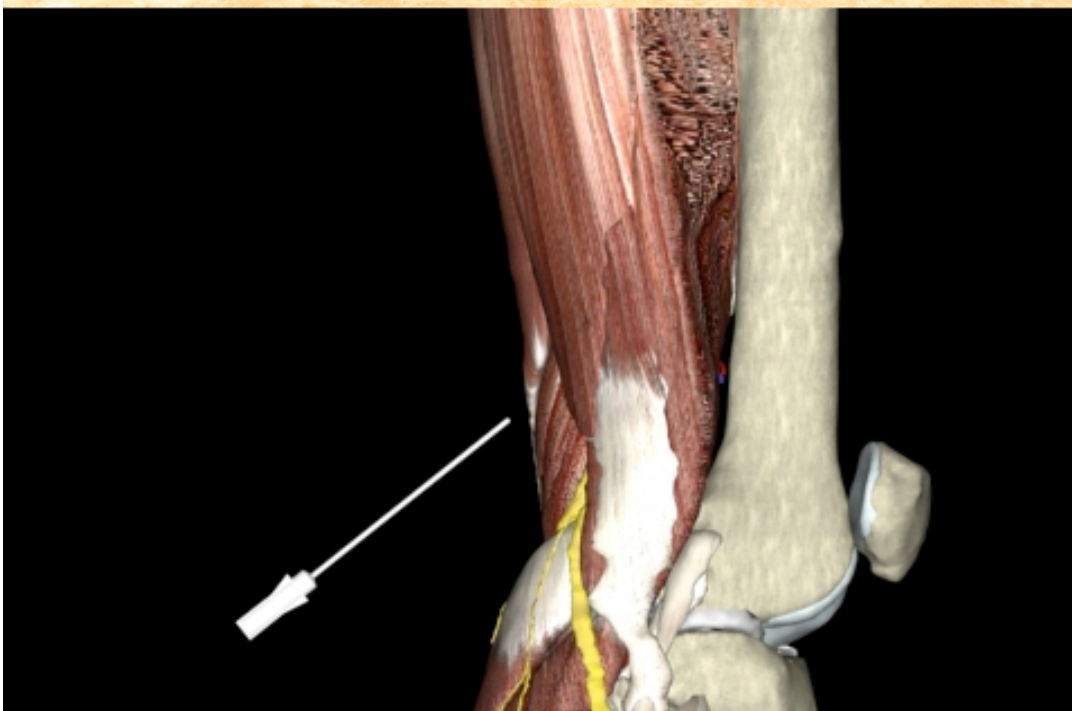

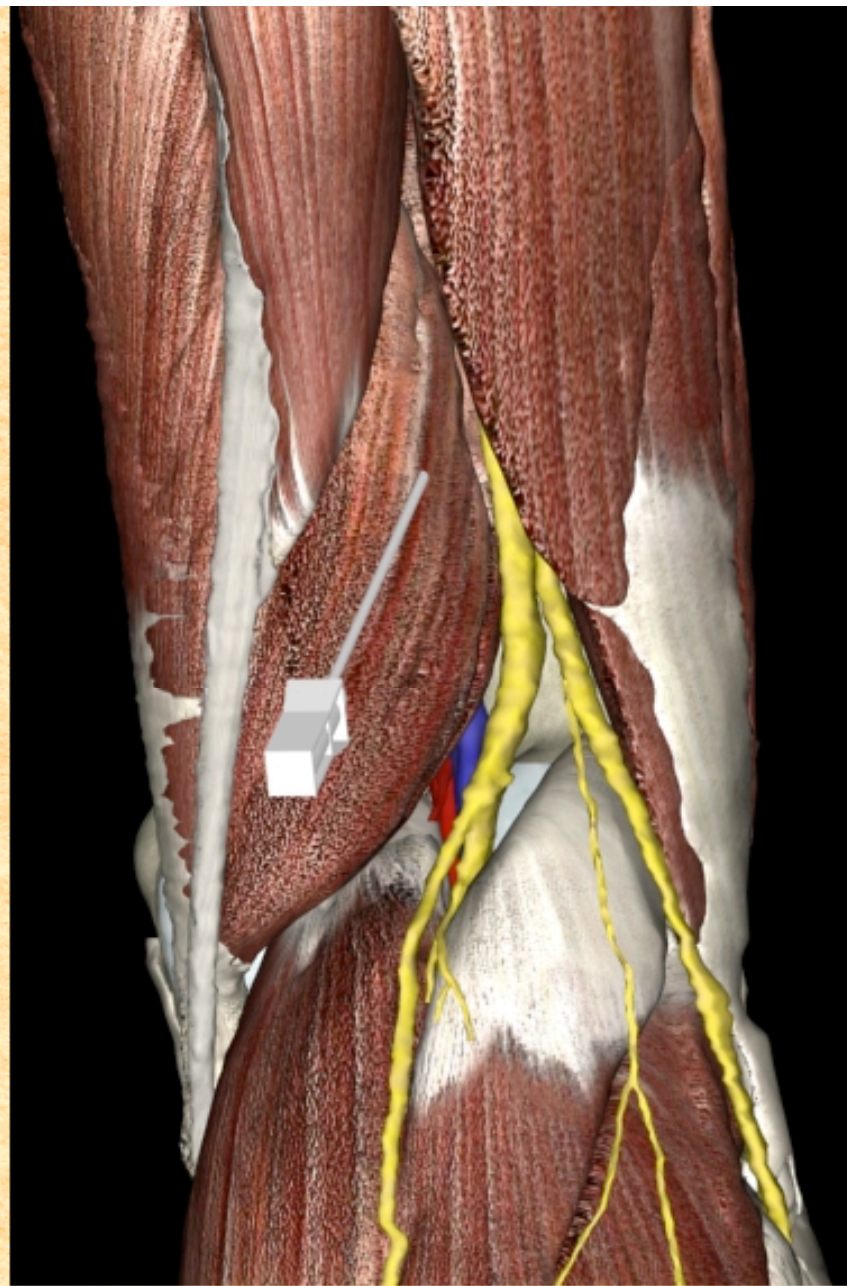

SCIATIC NERVE BLOCK at the POPLITEAL FOSSA





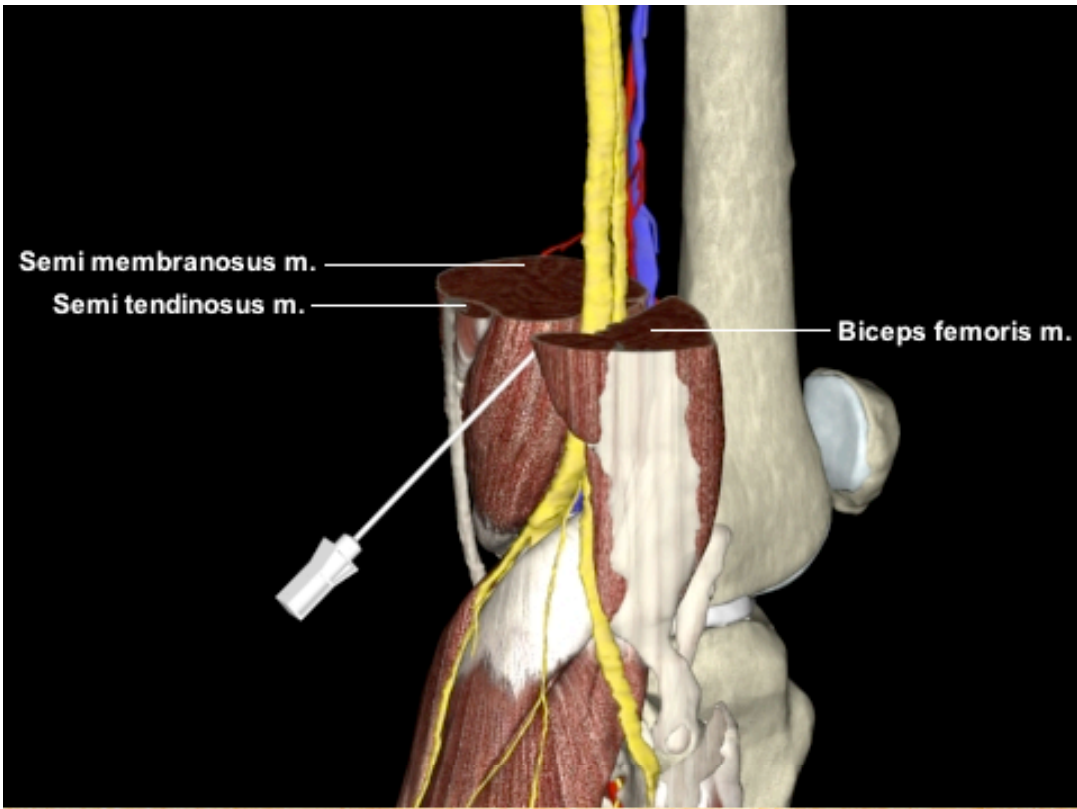

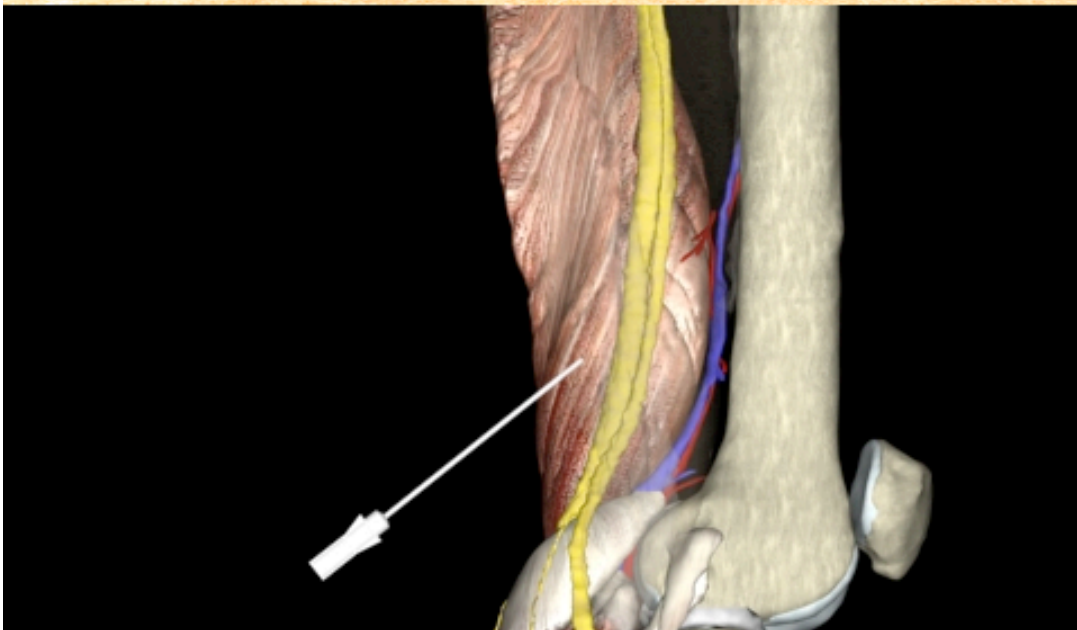

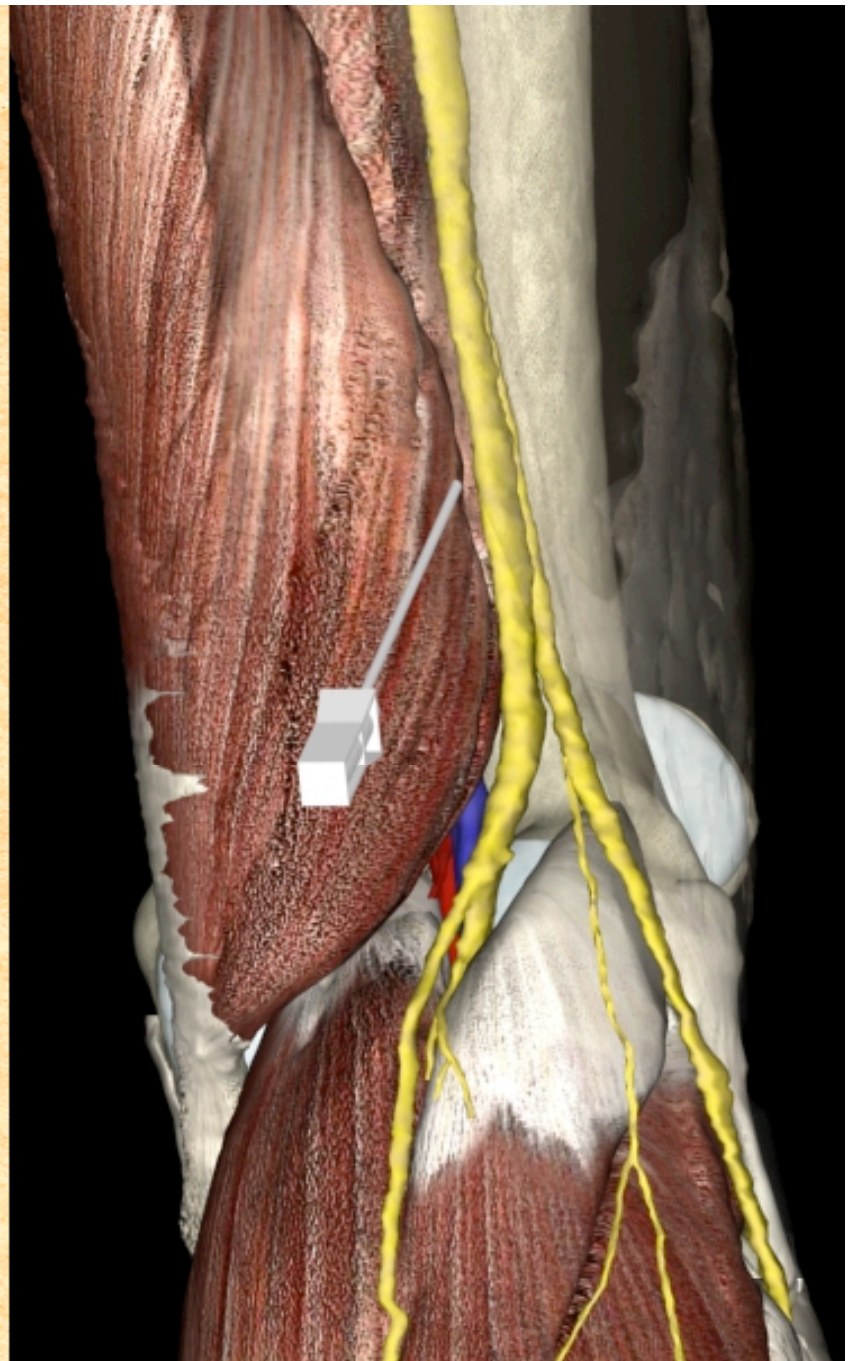

SCIATIC NERVE BLOCK at the POPLITEAL FOSSA



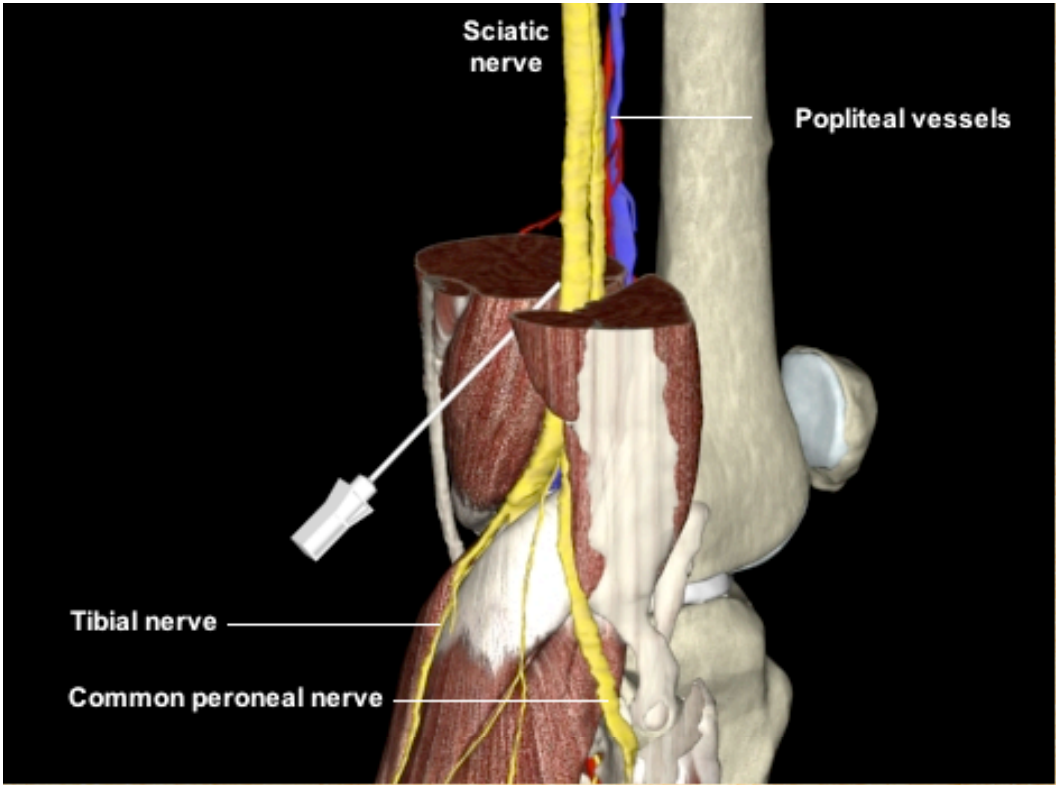

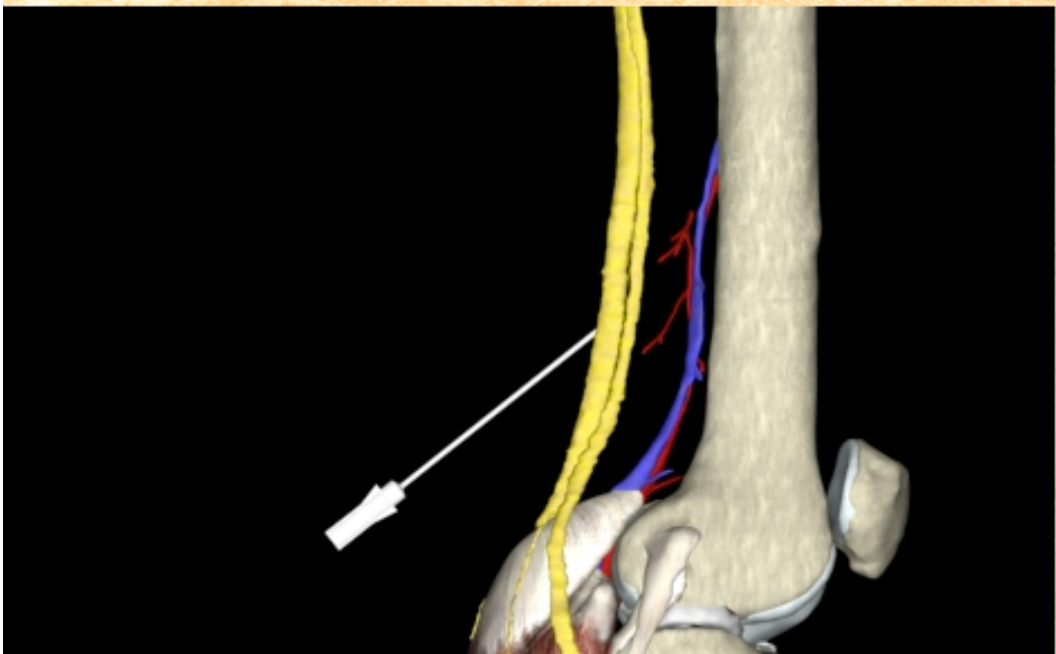

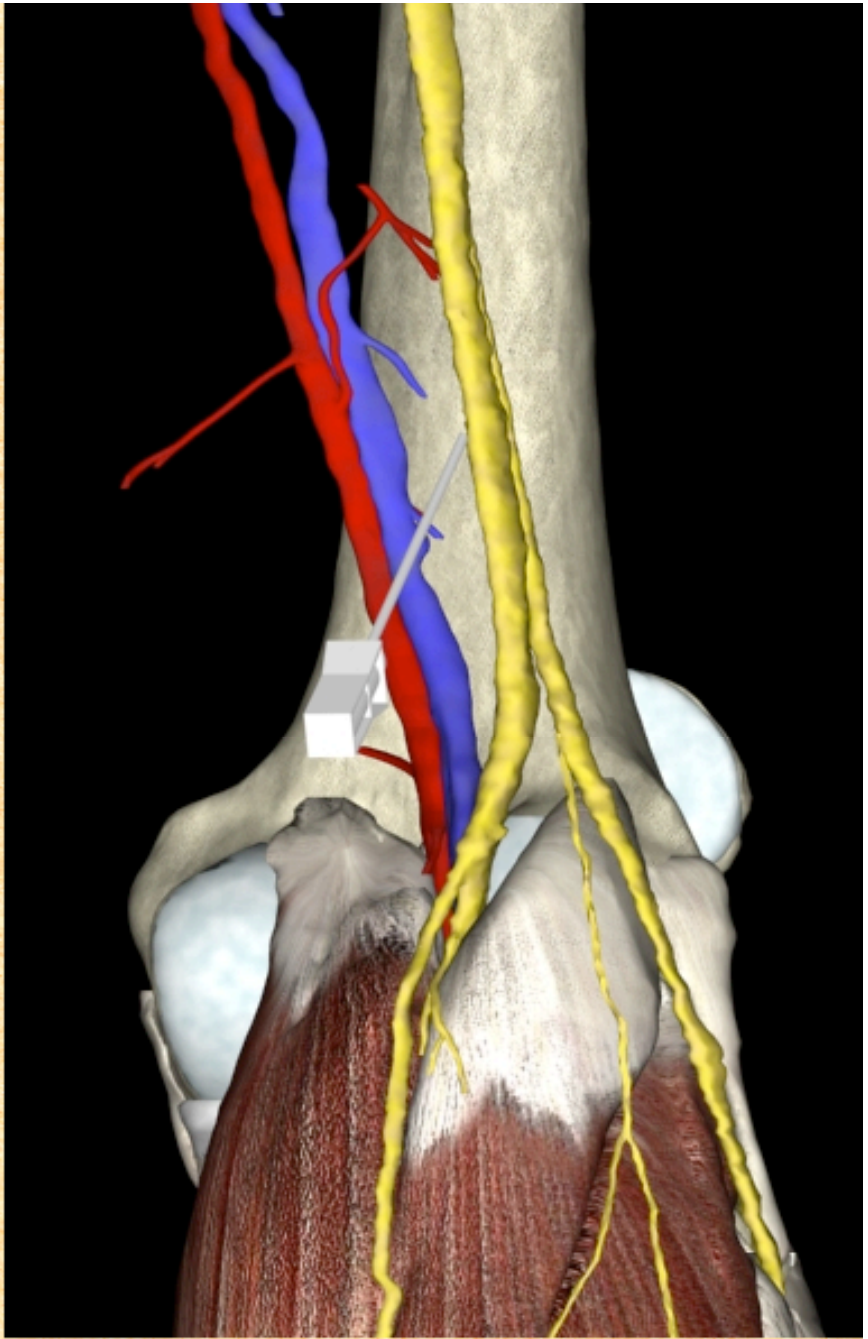

SCIATIC NERVE BLOCK at the POPLITEAL FOSSA